TAVOLE ANATOMICHE
APPARATO SCHELETRICO

Seconda Edizione

www.massimofranzin.it

Apparato scheletrico (visione anteriore)

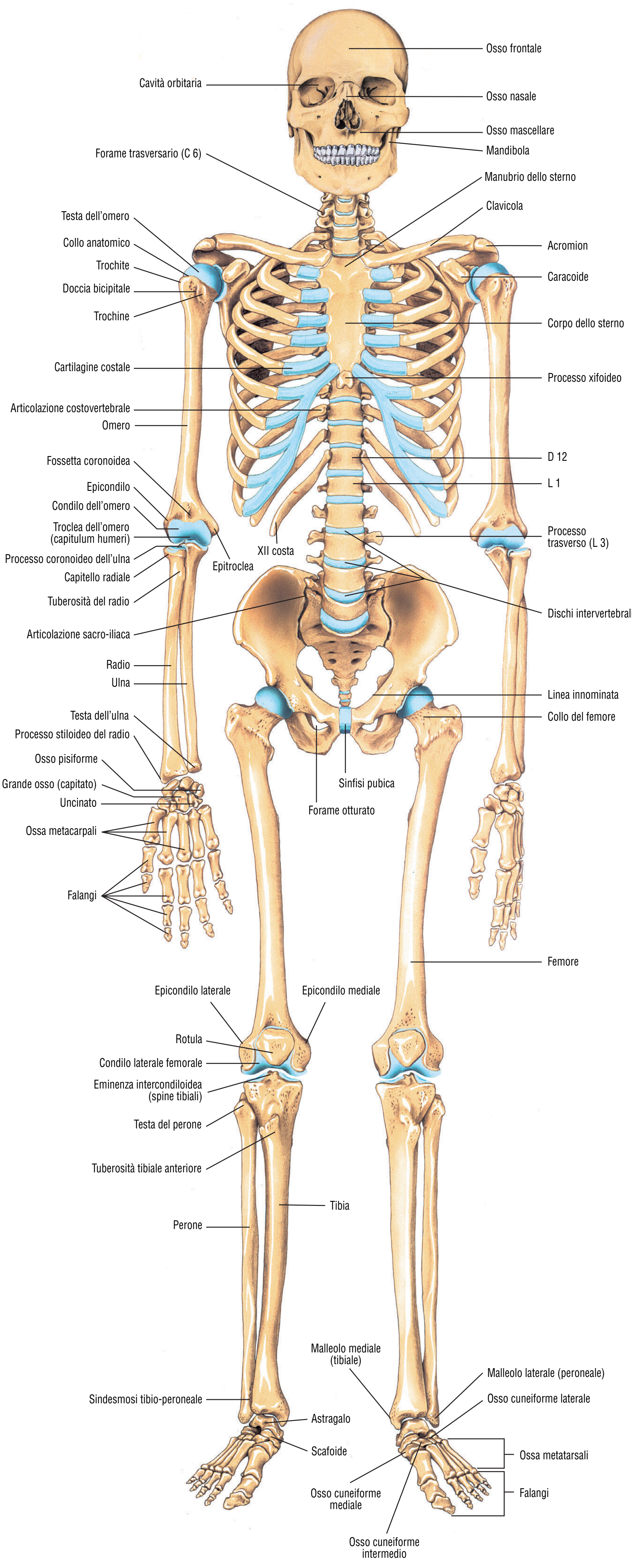

Apparato scheletrico (visione posteriore)

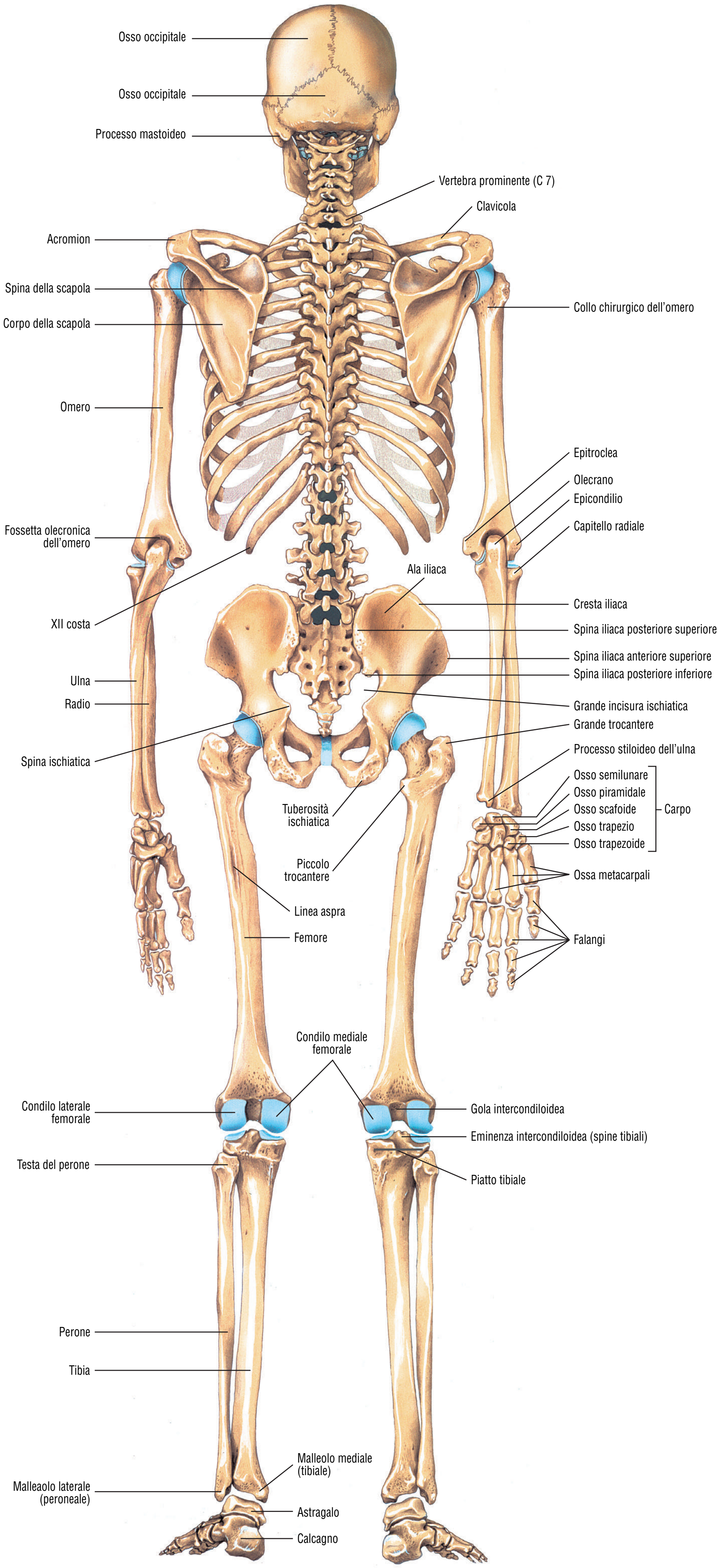

Apparato scheletrico (visione laterale)

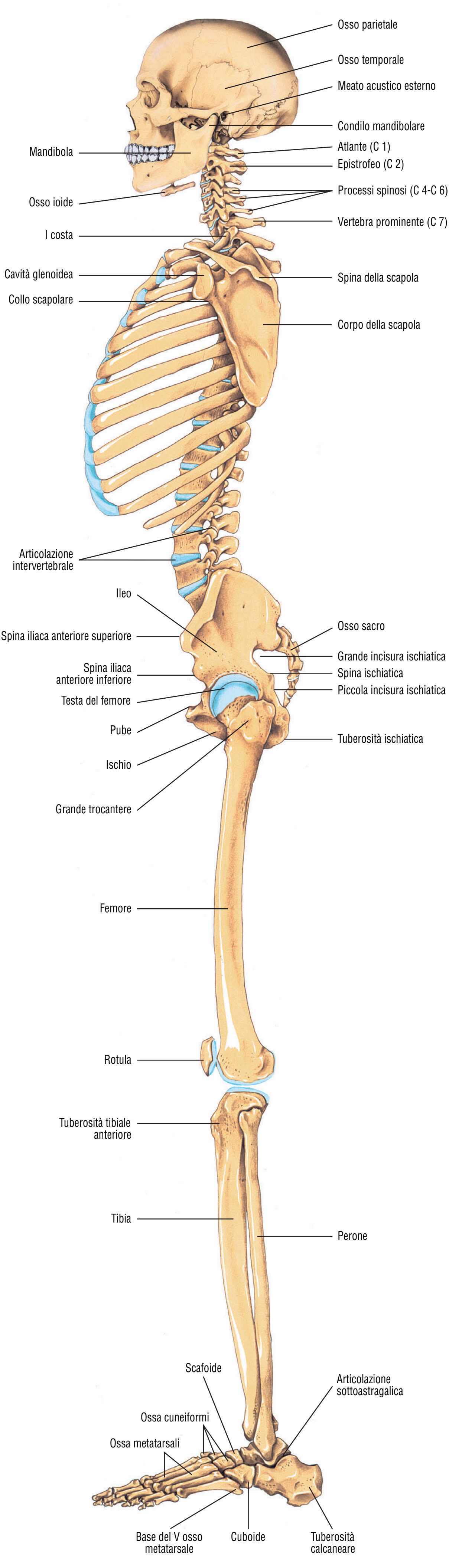

Colonna vertebrale

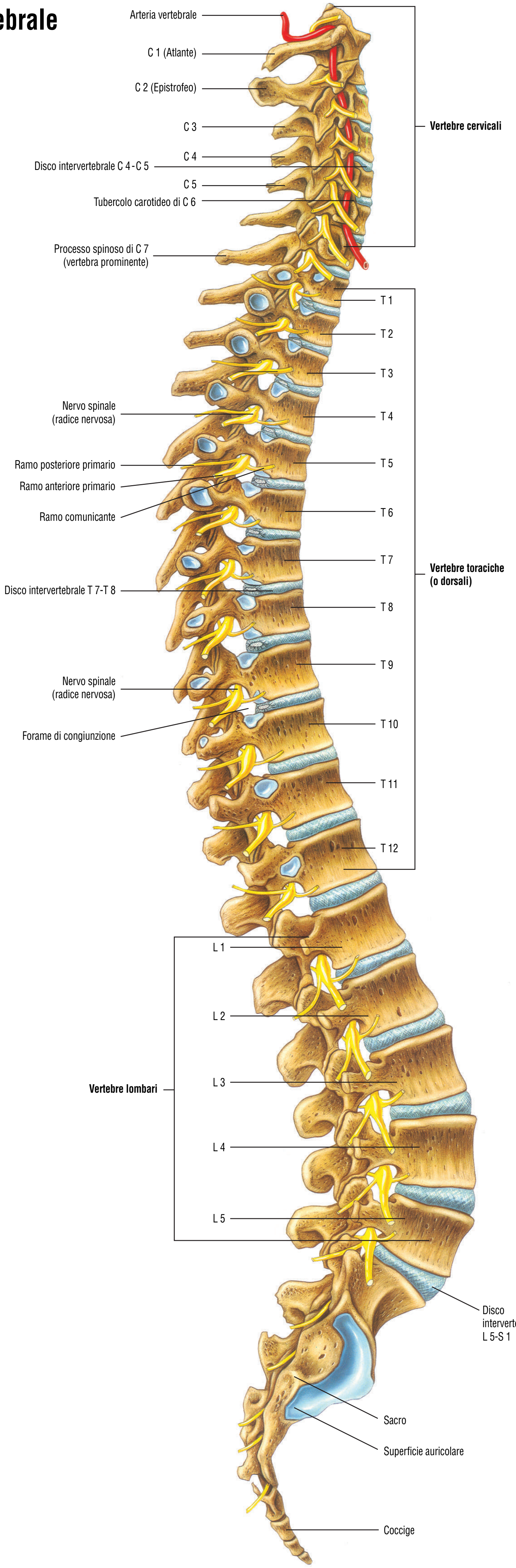

Atlante, epistrofeo e 3ª vertebra cervicale

Atlante (visione superiore)

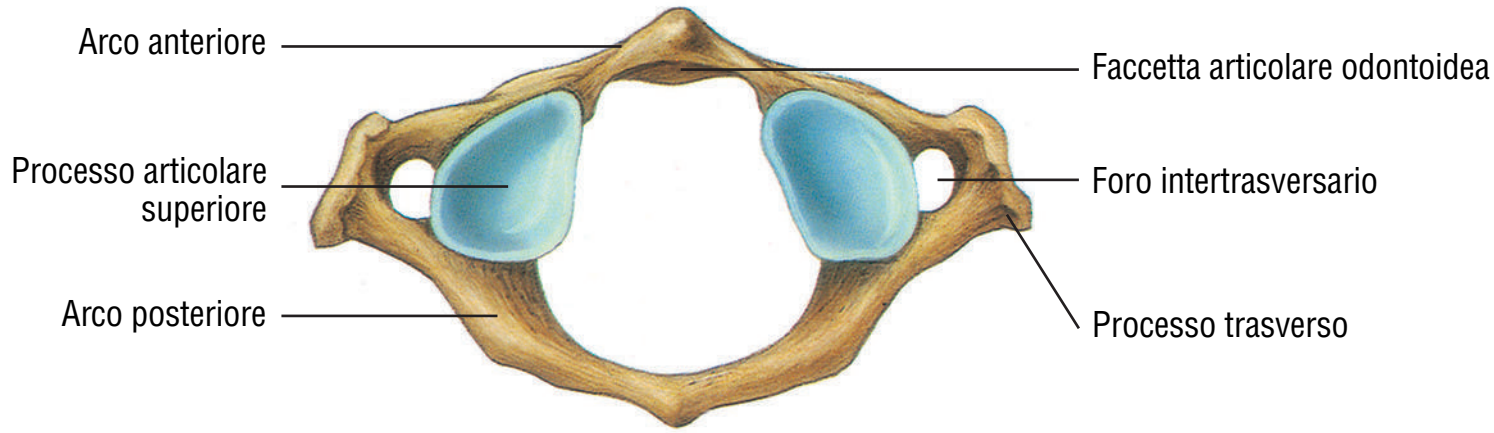

Epistrofeo (visione postero-superiore)

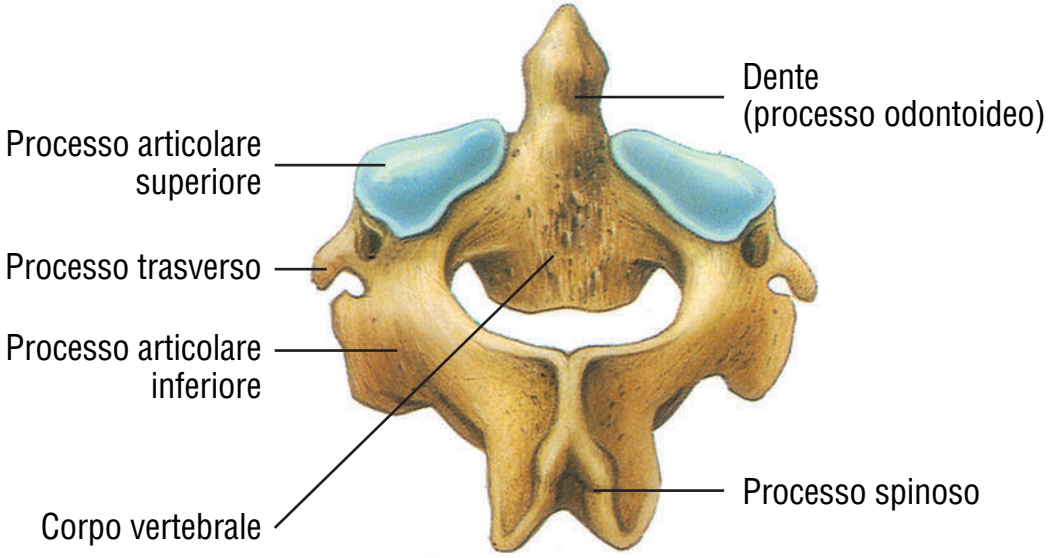

3ª vertebra cervicale (visione superiore)

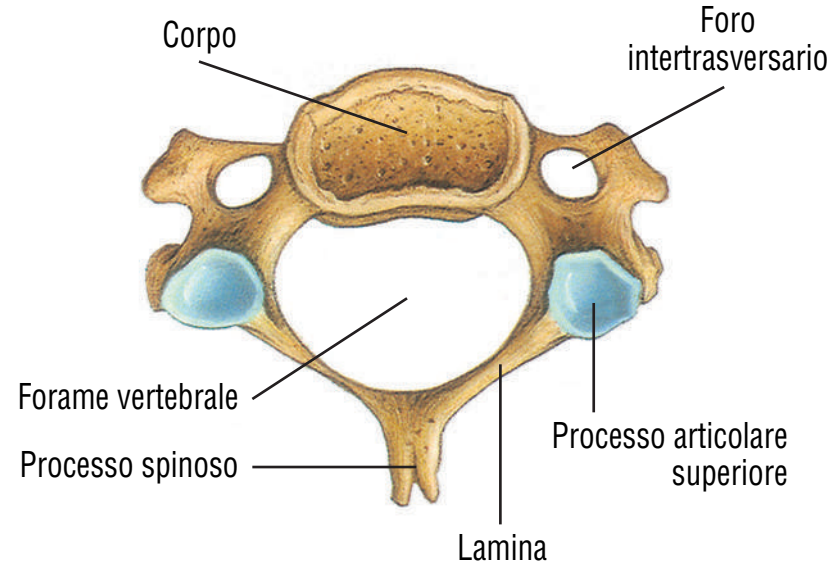

Anca (sezione frontale)

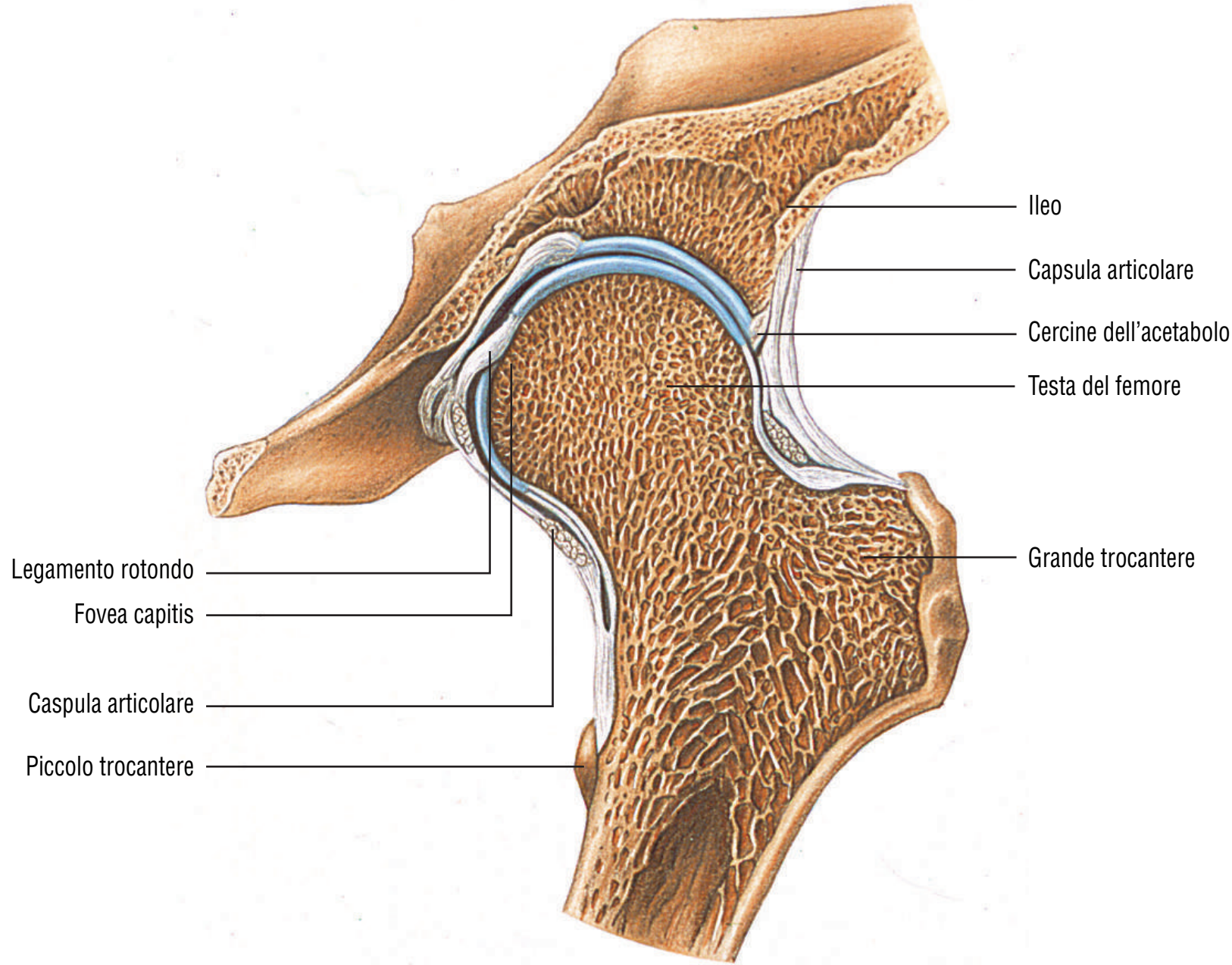

Emibacino destro (visione laterale)

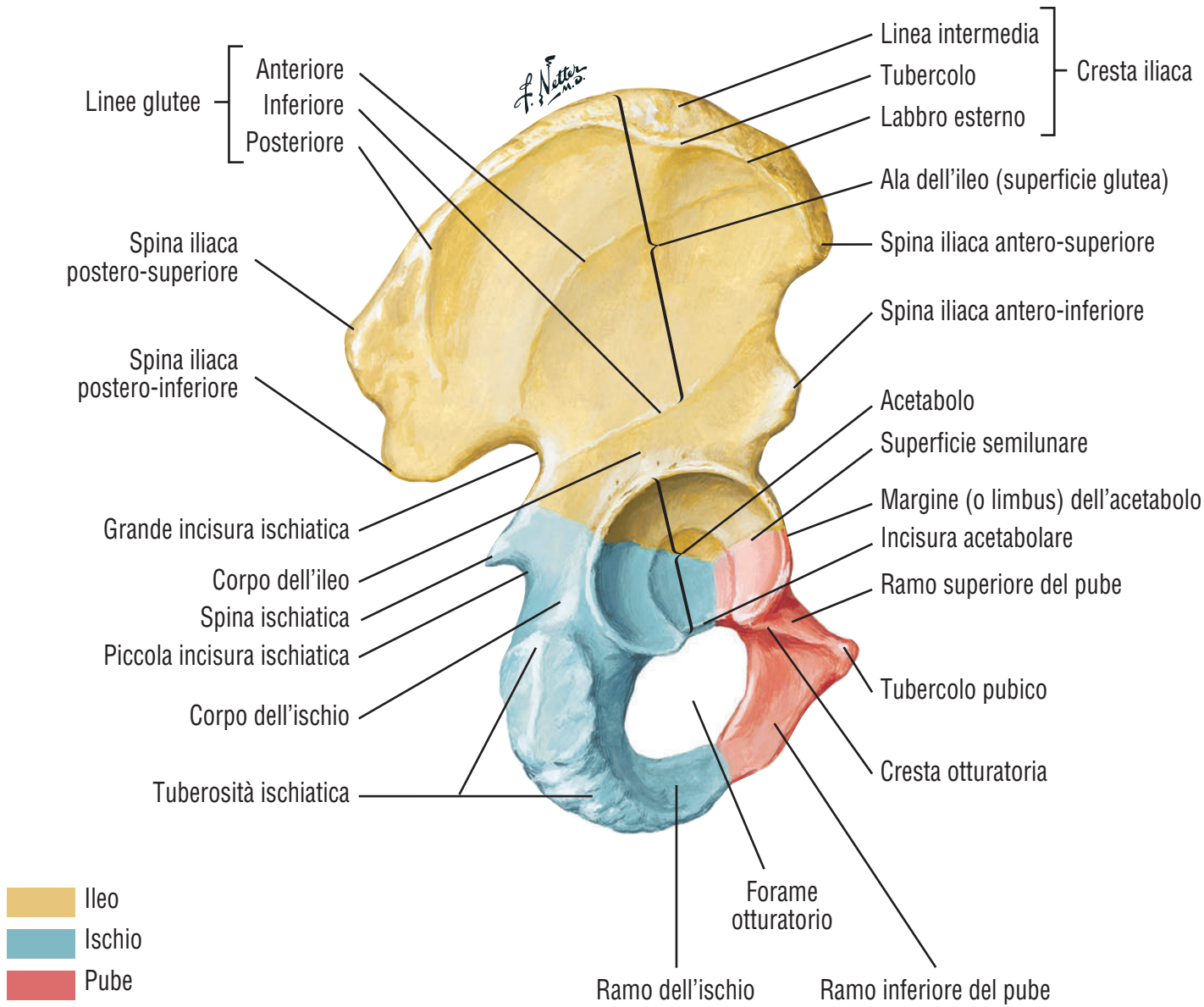

Spalla

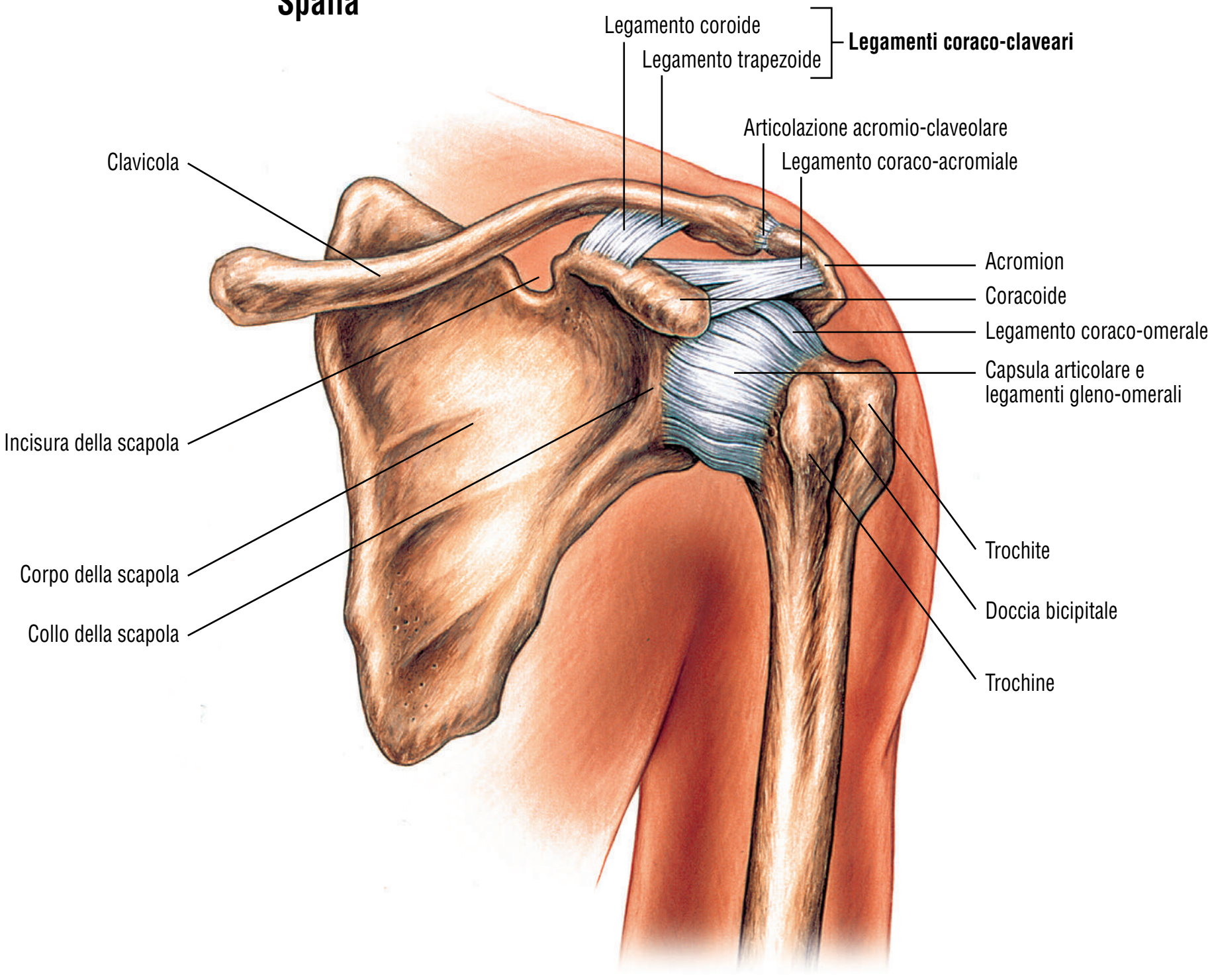
Legamento coroide
Legamento trapezoide
Legamenti coraco-claveari
Articolazione acromio-claveolare
Legamento coraco-acromiale
Clavicola
Acromion
Coracoide
Legamento coraco-omerale
Capsula articolare e
legamenti gleno-omerali
Incisura della scapola
Corpo della scapola
Collo della scapola
Trochite
Doccia bicipitale
Trochine

Polso e mano: ossa

VISIONE VOLARE

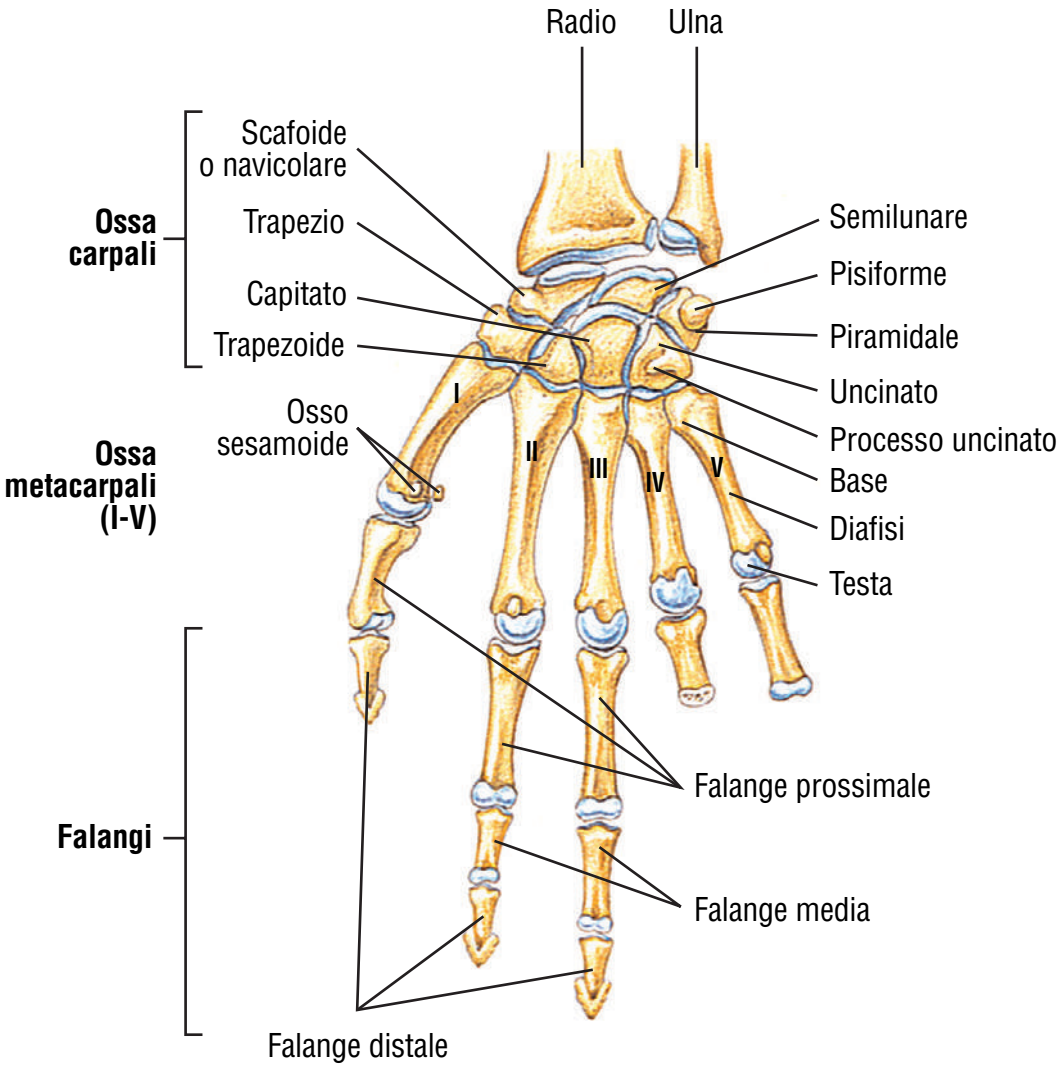

VISIONE DORSALE

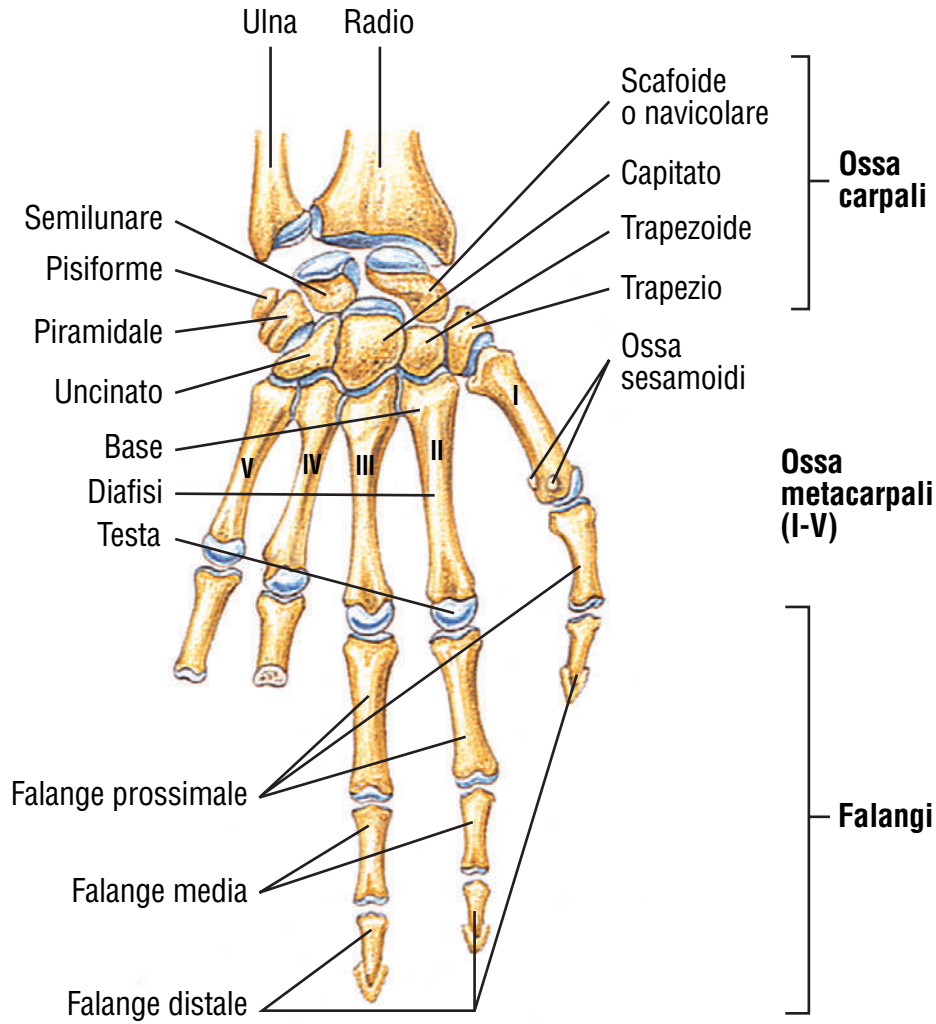
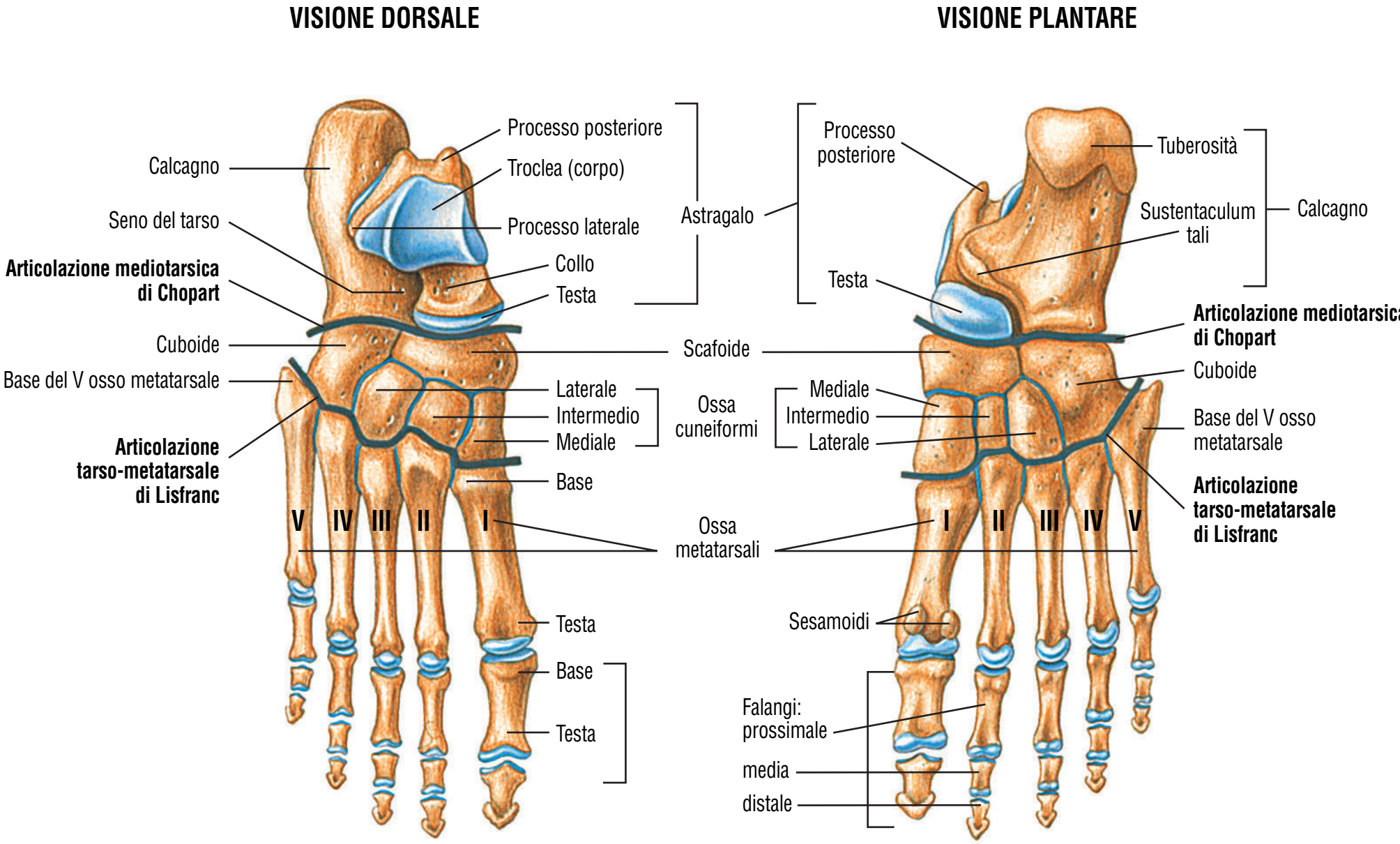
Piede: ossa (visione dorsale e plantare)